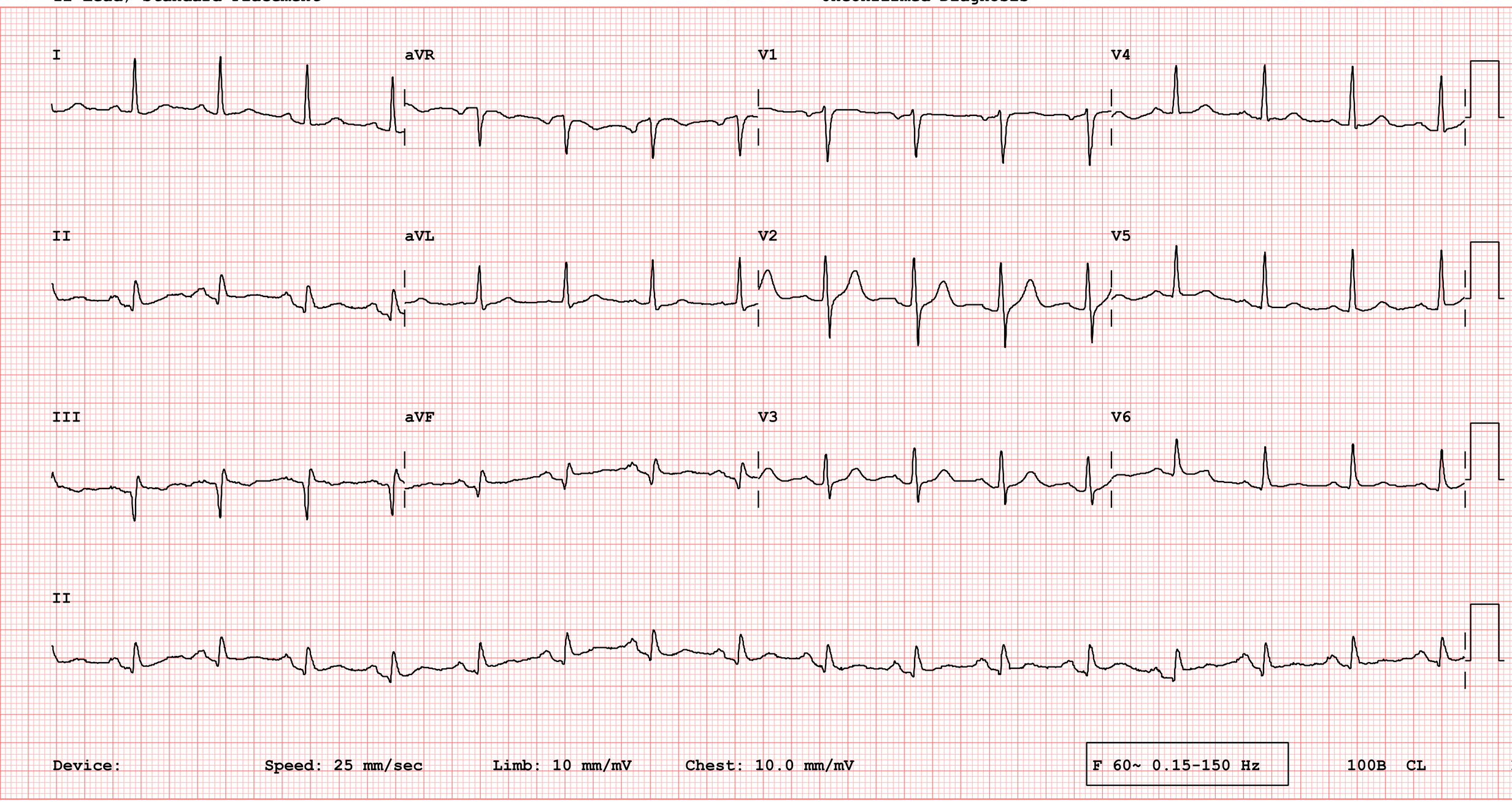
CHIDARA UMAMAHESWAR 31/10/2021 10:44:22

67 Years Male SRINIVASA HEART CENTRE,HNK,WGL.

Rate	97	. SINUS RHYTHM	normal P axis, V-rate 50- 99
RR	619	. CONSIDER LEFT ATRIAL ENLARGEMENT	wide or notched P waves
PR	165	. ABNORMAL R-WAVE PROGRESSION, EARLY TRANSITION	QRS area>0 in V2
QRSD	93	. INFERIOR INFARCT, OLD	Q >35mS, II III aVF
QT	339		
QTcB	431		
QTcF	398		
--AXIS--			
P	49		
QRS	14		
T	17		

- ABNORMAL ECG -

12 Lead; Standard Placement Unconfirmed Diagnosis



Device: Speed: 25 mm/sec Limb: 10 mm/mV Chest: 10.0 mm/mV F 60~ 0.15-150 Hz 100B CL P?